Review Article



Current Concepts in the Treatment of Traumatic C2 Vertebral Fracture: A Literature Review

Subum Lee, Junseok W Hur, Younggyu Oh, Sungjae An, Gi-Yong Yun, Jae-Min Ahn

Department of Neurosurgery.² Soonchunhvang University Cheonan Hospital. Soonchunhvang University College of Medicine. Cheonan. Korea

The integrity of the high cervical spine, the transition zone from the brainstem to the spinal cord, is crucial for survival and daily life. The region protects the enclosed neurovascular structure and allows a substantial portion of the head motion. Injuries of the high cervical spine are frequent, and the fractures of the C2 vertebra account for approximately 17–25% of acute cervical fractures. We review the two major types of C2 vertebral fractures, odontoid fracture and Hangman's fracture. For both types of fractures, favorable outcomes could be obtained if the delicately selected conservative treatment is performed. In odontoid fractures, as the most common fracture on the C2 vertebrae, anterior screw fixation is considered first for type II fractures, and C1-2 fusion is suggested when nonunion is a concern or occurs. Hangman's fractures are the second most common fracture. Many stable extension type I and II fractures can be treated with external immobilization, whereas the predominant flexion type IIA and III fractures require surgical stabilization. No result proves that either anterior or posterior surgery is superior, and the surgeon should decide on the surgical method after careful consideration according to each clinical situation. This review will briefly describe the basic principles and current treatment concepts of C2 fractures.

Key Words: Cervical vertebra axis · Hangman's fracture · Odontoid process · Spinal injuries · Spinal fractures.

INTRODUCTION

The etiology of spinal trauma and the nature of the vertebral column involved varies, with cervical fractures representing approximately one-half of all spine fractures⁸⁾. Fracture of C2 accounts for approximately 17–25% of acute cervical fractures^{29,33)}. C2 vertebral fractures include odontoid fractures and Hangman's fractures. It can be caused by axial compression, hyperflexion, or hyperextension injury. According to a national registry study between 1997 and 2014, the incidence

of C2 fractures increased from 3 to 6 per 100000. 51% of them were men, and the average age was 72⁴²⁾. Surgery was more likely to be performed on patients who were male, younger, and had spinal cord injuries. The treatment plan would involve conservative treatments, such as rigid fixation with a cervical collar or halo vest, or surgical fixation³⁵⁾. Surgical fixation techniques for C2 fracture are varied and include C1-2 fusion using C1 screws and C2 translaminar, pars or pedicle screw fixation^{9,22,24,26)}, anterior odontoid screw placement^{10,37)}, and occipital plate techniques, among others. Because of the

Department of Neurosurgery, Soonchunhyang University Cheonan Hospital, 31 Suncheonhyang 6-gil, Dongnam-gu, Cheonan 31151, Korea Tel: +82-41-570-3650, Fax: +82-41-572-9297, E-mail: jmstarry21@naver.com, ORCID: https://orcid.org/0000-0002-3427-8807

This is an Open Access article distributed under the terms of the Creative Commons Attribution Non-Commercial License (http://creativecommons.org/licenses/by-nc/4.0) which permits unrestricted non-commercial use, distribution, and reproduction in any medium, provided the original work is properly cited.

[•] Received: May 16, 2023 • Revised: July 12, 2023 • Accepted: July 14, 2023

[·] Address for correspondence : Jae-Min Ahn

unique anatomical structure and injury type of the C2 vertebra, it is essential to understand the classification of injury and surgical indications when establishing a treatment strategy. Furthermore, understanding the most recent consensus on C2 vertebral fracture could aid in the proper outcome. The purpose of this study is to gain a better understanding of the current treatment concept of C2 vertebral fracture.

ANATOMY OF C2 VERTEBRA

C2 vertebrae are anatomically different from the C1 and subaxial cervical spine (C3–7). The presence of the dens or odontoid process is the axis's most distinctive anatomic feature. The dens result from the axis fusion with the atlas's vertebral body remnant^{3,21)}. Its primary role is to smooth the transition across the upper and lower cervical spines, which is made possible by its articulating facets. The superior facets are located anterior and lateral, while the inferior facets are located posterior⁴⁶⁾. A catastrophic outcome from high cervical surgery is possible because of iatrogenic neurovascular injury^{23,44,52)}. Surgeons must identify the anomaly in the C2 vertebrae and make a plan prior to surgery. The most common anatomical variations are high-riding vertebral arteries and

narrow pedicle sizes²⁵⁾. Tortuosity of the intra-C2 vertebral artery was more significant in the female sex and it also increased with aging. The different courses of the vertebral artery significantly influenced the pedicle diameter²⁷⁾.

ODONTOID FRACTURE

Classification

Odontoid fractures account for 9–15% of cervical spine fractures in the adult population, and their incidence increases with the aging population ^{16,50)}. These fractures can occur in young patients in cases of high-kinetic traumatism but often affect the aging population, after minor trauma ⁴⁰⁾. The Anderson and D'Alonzo classification ⁴⁾, which identifies the level of the fracture line, is the most widely used classification method. Based on the anatomic location on plain radiographs, they divided these fractures into three categories. Avulsion fractures of the apical ligament are type I fractures that affect the apex of the odontoid. They are uncommon and, unless they are linked to occipital-cervical dislocation, are regarded as safe injuries. Type II fractures, which occur at the intersection of the odontoid and the body of C2, have the highest chance of nonunion because of the weaknesses of the blood supply and

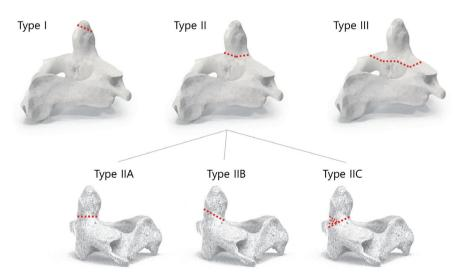

Fig. 1. Grauer's treatment-oriented classification of odontoid fractures. Type I, above inferior aspect of C1 anterior arch; type IIA, transverse fracture without comminution and displacement <1 mm; type IIB, anterior superior to posterior inferior transverse fracture and/or displacement >1 mm; type IIC, anterior inferior to posterior superior or comminuted fracture; type III, including at least one of the superior articular facets of C2. The illustration was drawn by the authors based on spine images with existing sources. The upper illustration is based on "Cervical Vertebrae C2 Axis White" (https://www.pixelsquid.com/png/cervical-vertebrae-c2-axis-white-2304465720911599106?image=G03), and the lower on "Real Cervical Vertebrae C2 Axis 01 3D model" (https://www.turbosquid.com/3d-models/cervical-vertebrae-c2-axis-3d-model-1520453).

bone density associated with the high amount of biomechanical constraints in the dens^{19,43)}. Type III fractures involve the body of C2, not the odontoid bone, and are not genuine odontoid fractures. Unless they are substantially displaced, these fractures are typically stable.

However, there are still a variety of fracture patterns, particularly in type II fractures, that can lead to unusual treatment situations. In order to address this point, Grauer et al.¹⁷⁾ proposed expanding type II to include subtypes. Minimally shifted or nondisplaced is the definition of type IIA. A fracture of type IIB is one that extends from the anterior-superior to the posterior-inferior or has displaced transverse fractures. An anterior odontoid screw could be used to repair this fracture pattern. A displaced fracture classified as type IIC must either have significant comminution or extend from the anterior-inferior to the posterior-superior (Fig. 1).

Treatment strategy

Treatment options for odontoid fractures are either conservative or surgical. Surgical options include mainly anterior odontoid screw fixation and posterior atlantoaxial arthrodesis. According to the recommendations of a recent international neurosurgical committee survey, general recommendations for odontoid fracture type IIB was suggested anterior screw fixation, and type IIC demands posterior C1–2 fusion²⁾.

In a systematic review for the efficacy of conservative treatment with halo vest, the effect of conservative treatment on types I and III was quite reliable. Among 660 odontoid fractures, of which 511 were type II, 147 type III, and two type I fractures. Healing was observed in all type I fractures (100% rate of healing). In type II fracture, healing occurred in 71% of patients. In type III fracture, healing occurred in 94% of patients³³⁾.

Type II fractures are clinically challenging as nonunion rates following conservative management range from 24% and 88%^{5,18)}. The most frequent cervical spine fractures in people aged 70 years or later are type II fractures³⁸⁾. The prevalence of these fractures will keep growing because the population is aging⁷⁾. Due to the low probability of successful fusion without stabilization, particularly in elderly patients and cases with significant bony displacement, surgical stabilization at C2 is most usually performed for type II fractures. Anterior odontoid screw fixation is an ideal surgical option to stabilize type II fractures, because it provides a high union rate without

limiting neck motion⁴⁸⁾. In a retrospective study including 41 patients with a type II and shallow rostral type III odontoid fracture, anterior odontoid screw fixation resulted in a solid bony union in 33 patients (80.5%), fibrous union in three (7.3%), and nonunion in five (12.2%). The incidence of fusion failure significantly increased when surgery was delayed for more than 1 week and a fracture "gap" of 2 mm or more¹¹⁾.

For anterior odontoid screw fixation, the interval from injury to operation and fracture "gap" are significantly associated with fusion failure²⁾. Besides this, several recognized anatomical contraindications exist for anterior odontoid screw fixation, including a comminuted fracture at the base of the dens and a disrupted transverse ligament^{1,15,28,39)}. According to a study by Subach et al.⁴⁷⁾, sagittally oblique fractures should be considered a contraindication for this type of fixation. However, contrary to this finding, Cho and Sung¹⁰⁾ concluded that even in cases where the fracture lines of type II and rostral shallow type III fractures are oriented in an anterior oblique direction, anterior odontoid screw fixation may still be a feasible option.

Treatment options are debatable when a type II odontoid fracture coexists with a C1 fracture. Rigid immobilization has an 83% success rate in managing fractures with atlanto-dental interval (ADI) less than 5 mm³⁴. In the case of more than 5 mm ADI, early surgical stabilization and fusion (C1–2 fusion) have proved effective in treating fractures³⁴. ADI >5 mm indicates the presence of instability in this subtype of fractures, and a high failure probability with external immobilization alone should be considered².

HANGMAN'S FRACTURE

Classification

The definition of Hangman's fracture is traumatic spondy-lolisthesis of the axis due to a bilateral fracture of the C2 pars interarticularis. This fracture type was initially identified in people who were sentenced to death by hanging, but it is now more frequently caused by seatbelt loading in car accidents⁵¹. Around 15% to 20% of cervical spine injuries are Hangman's fractures. The reported incidence of the neurological deficit caused by Hangman's fractures has varied and ranged from 6.5% to 25%³⁰. The classification system for Hangman's Fracture was first described by Effendi et al.¹³ and later modified

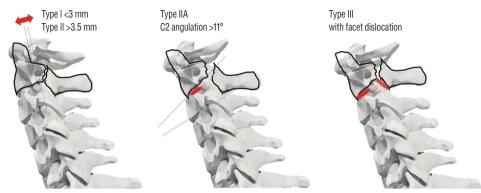

Fig. 2. Levine-Edwards Hangman's fracture classification. The anterior translation is measured as the distance between a line drawn parallel to the posterior margin of the body of the C3 and the posterior margin of the body of the C2 at the level of the disc space between the C2 and C3. Angulation is calculated as the angle between the inferior endplate of the C2 and the inferior endplate of the C3. The illustration was drawn by the authors based on spine images with existing source (www.MedicalGraphics.de, the license (CC BY-ND 4.0 EN).

by Levine and Edwards²⁹⁾. The classification is based on translation and angulation between C2 and C3 (Fig. 2).

Type I is the most common, and bilateral pars fractures with translation less than 3 mm and without angulation. The discs and ligaments are intact in this type of fracture. Type I fractures are the result of a hyperextension-axial loading force.

Damage to the C2–C3 disc and the posterior longitudinal ligament, as well as anterior C2 displacement on C3 of at least 3.5 mm and angulation with respect to the neural arch, are characteristics of type II Hangman's fractures. In this type, the capsules of the C2–C3 joint are intact. An extension and axial loading followed by a flexion and compression load are assumed to be the combined mechanism resulting in type II fractures. It may lead to neurological deterioration and vertebral artery injury.

Especially in type IIA, the C2 body is more than 11 degrees out of alignment with the C2 neural arch and the C2 is anteriorly displaced on the C3. In contrast to the conventional type II, the fracture line tends to be more horizontally oriented or in the axial plane, and the disc space behaves with angular deformity and lacks translation. This specific type of fracture, which generally occurs by a flexion force applied to the C2 vertebrae, results in a more unstable injury pattern.

Severe neurological damage is frequently related to type III. Type III fractures result in a fracture of the neural arch in addition to the dislocation of the bilateral facets and an unstable injury pattern. Destruction of the C2–C3 disc causes the complete dislocation of C2 on C3. Due to injury to the posterior capsule, the neural arch is totally unrestrained. A primary flexion force causes type IIA and type III fractures. Especially,

it was suggested that type III injuries are caused by flexion compression.

Concomitant lesions may be seen on the computed tomography (CT) scan, particularly at the C1 and C1–C2 junctions. In order to correctly diagnose injury to all tissues, including the ligaments and discs, the current suggestion is to conduct a magnetic resonance imaging scan additionally⁵¹⁾. In addition, a CT-angiography is advised to check for concurrent damage to the vertebral arteries if the fracture line passes through the transverse foramen or if the anterior displacement of C2 reaches 3.5 mm^{14,20,45)}.

Treatment strategy

It is still debatable what the best treatment option is for a Hangman's fracture. According to Effendi's and Levine and Edwards' modified classification of fractures, treatment decisions are based in part on the type of fracture. Conservative treatment should be reserved for stable type I fractures in patients with no neurological deficit. Conservative treatment has resulted in favorable outcomes with high bone healing rates in this indication. The plenty of blood supply and predominantly cancellous nature of C2 lateral mass may explain the success of non-operative treatment^{41,51)}.

According to a systematic review by Li et al.³¹⁾, the healing rate of type I fractures was reported to be 100% without surgical intervention. The authors concluded that most hangman's fractures could be effectively managed through the application of traction and external immobilization, particularly in cases classified as type I. Furthermore, for specific stable type I and type II fractures, non-rigid external fixation was consid-

ered adequate as a standalone treatment option³¹⁾.

There are numerous methods for external immobilizing these fractures, including the hard collar, Minerva jacket, sternal occipital mandibular immobilizer brace, and halo vest. No studies have discovered any differences between using a rigid collar and the halo vest to immobilize these fractures^{36,49}. According to a recent international neurosurgical committee survey, halo vest should not be used as a conservative therapy for Hangman's fracture due to its possible complications. Instead, use a rigid collar. All of them agreed on this point completely².

Unstable type II Hangman's fractures (type IIA) and type III patterns are indications for surgery, and both anterior and posterior approaches have been used. The advantage of the anterior approach (C2–C3 discectomy, interbody fusion, and plate fixation) is technically simple and a relatively short fusion construct. However, the anterior approach does not treat

the disconnected posterior arch of C2, and instability persists during flexion and extension. For this reason, it is considered that C2–3 posterior screw fixation and fusion are more biomechanically robust than the anterior approach^{6,12)}. A cadaveric study reported that the biomechanical comparison of stabilization techniques on Hangman's fracture and posterior C2–C3 screw and rod construction was found to be more effective in stabilizing Hangman's fracture than anterior cervical plating and C2 pars screwing¹²⁾.

In a systemic review of 417 patients who underwent surgery for a Hangman's fracture, 200 had an anterior approach, 193 had a posterior approach, and 24 had a combination of both approaches. They reported no significant differences in mortality, complications, treatment failure, or fusion rates between surgical approaches³⁶. In the literature, authors advocate for an isolated C2 pedicle construct or a posterior C2–C3 fusion if the fracture can be lagged together. If a transpedicu-

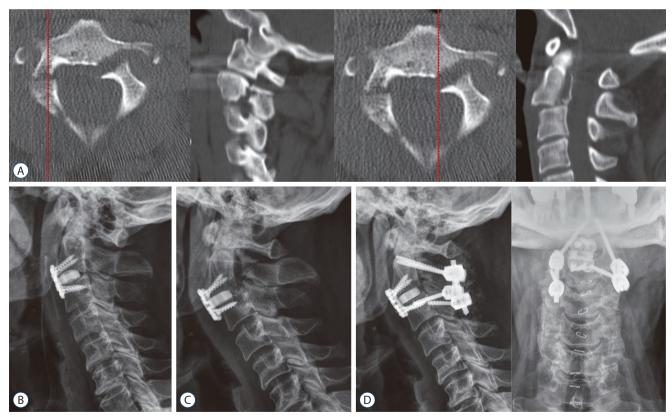

Fig. 3. A : A 71-year-old male patient visited the emergency room after a fall down. He was diagnosed with Hangman's fracture on the initial computed tomography. The dislocated C2 vertebra protrudes anteriorly from the C3 vertebra. According to the literature, anterior-posterior combined surgery is being considered; (B) after successful reduction with an anterior approach, C2–3 interbody fusion and plate fixation was performed; (C) on the fifth postoperative day, re-dislocation with cage migration and screw pull-out occurred; (D) on the sixth day after surgery, posterior C2–3 screw fixation surgery was additionally performed for reduction and stabilization.

lar lag screw is not possible, they then advocate for an ACDF in a young patient and a C1–C3 posterior fusion in an elderly patient ^{36,49}. The literature has also described the use of an anterior-posterior combination technique for C2–C3 fusion. Although type II, IIA, and type III fractures could be treated with this method, it is typically only used for fractures with considerable displacement and a dislocated C2 vertebral body anterior to the C3 vertebra (Fig. 3)³²⁾. In a recent international neurosurgical committee survey, anterior-posterior combination surgery may be necessary for type III fracture (89% agreed)²⁾. Meanwhile, in some cases of C2–3 disc was intact, direct repair of the pars fracture with only C2 screw across the fracture line has the advantage of preserving the motion of the axis. Naturally, instability at the C2–C3 level is not addressed successfully.

CONCLUSIONS

Despite widespread interest among spinal neurosurgeons in treatments for C2 fracture, optimal treatment remains a point of argument. Particularly in the delicate surgical decision of complex high cervical injuries that are sometimes encountered, and older patients with comorbidities and low bone quality. However, there was broad agreement that surgical stabilization and fusion should be considered in cases of type 2 odontoid fractures involving C1–2 segment injury with an ADI of more than 5 mm, Hangman's fracture with a C2–3 angulation of more than 11°, or failure of external immobilization. Recognition and proper management of cervical fractures are necessary, given the high rate of morbidity in this critical segment. Randomized controlled trial trials are also required to address the controversial management of fractures.

AUTHORS' DECLARATION

Conflicts of interest

No potential conflict of interest relevant to this article was reported.

Informed consent

This study does not require informed consent.

Author contributions

Conceptualization: SL, JMA; Data curation: SA, GYY; Funding acquisition: JMA; Project administration: JMA; Visualization: SL, JWH, YO; Writing - original draft: SL; Writing - review & editing: JWH, YO, SA, GYY

Data sharing

None

Preprint

None

ORCID

Subum Lee	https://orcid.org/0000-0003-4732-8137
Junseok W Hur	https://orcid.org/0000-0002-2753-1659
Younggyu Oh	https://orcid.org/0000-0002-7805-9884
Sungjae An	https://orcid.org/0000-0003-2033-6049
Gi-Yong Yun	https://orcid.org/0000-0003-1320-0207
Jae-Min Ahn	https://orcid.org/0000-0002-3427-8807

Acknowledgements

This work was supported by the Soonchunhyang University Research Fund.

References

- Agrillo A, Russo N, Marotta N, Delfini R: Treatment of remote type II axis fractures in the elderly: feasibility of anterior odontoid screw fixation. Neurosurgery 63: 1145-1150; discussion 1150-1151, 2008
- Alves OL, Pereira L, Kim SH, Grin A, Shimokawa N, Konovalov N, et al.: Upper cervical spine trauma: WFNS spine committee recommendations. Neurospine 17: 723-736, 2020
- 3. An S, Hyun SJ: Pediatric spine trauma. **J Korean Neurosurg Soc 65:** 361-369, 2022
- Anderson LD, D'Alonzo RT: Fractures of the odontoid process of the axis. J Bone Joint Surg Am 56: 1663-1674, 1974
- Apuzzo ML, Heiden JS, Weiss MH, Ackerson TT, Harvey JP, Kurze T: Acute fractures of the odontoid process. An analysis of 45 cases. J Neurosura 48: 85-91. 1978
- Arand M, Neller S, Kinzl L, Claes L, Wilke HJ: The traumatic spondylolisthesis of the axis. A biomechanical in vitro evaluation of an instability model and clinical relevant constructs for stabilization. Clin Biomech

(Bristol, Avon) 17: 432-438, 2002

- Asemota AO, Ahmed AK, Purvis TE, Passias PG, Goodwin CR, Sciubba DM: Analysis of cervical spine injuries in elderly patients from 2001 to 2010 using a nationwide database: increasing incidence, overall mortality, and inpatient hospital charges. World neurosurg 120: e114-e130, 2018
- Bhimani AD, Chiu RG, Esfahani DR, Patel AS, Denyer S, Hobbs JG, et al.: C1-C2 fusion versus occipito-cervical fusion for high cervical fractures: a multi-institutional database analysis and review of the literature. World Neurosurg 119: e459-e466, 2018
- Byeon Y, Lee BJ, Park JH: Freehand placement of the c1 pedicle screw using direct visualization of the pedicle anatomy and serial dilatation.
 Korean J Neurotrauma 16: 207-215, 2020
- Cho DC, Sung JK: Is all anterior oblique fracture orientation really a contraindication to anterior screw fixation of type II and rostral shallow type III odontoid fractures? J Korean Neurosurg Soc 49: 345-350, 2011
- Cho DC, Sung JK: Analysis of risk factors associated with fusion failure after anterior odontoid screw fixation. Spine (Phila Pa 1976) 37: 30-34, 2012
- Duggal N, Chamberlain RH, Perez-Garza LE, Espinoza-Larios A, Sonntag VK, Crawford NR: Hangman's fracture: a biomechanical comparison of stabilization techniques. Spine (Phila Pa 1976) 32: 182-187, 2007
- Effendi B, Roy D, Cornish B, Dussault RG, Laurin CA: Fractures of the ring of the axis. A classification based on the analysis of 131 cases. J Bone Joint Surg Br 63-B: 319-327, 1981
- Fassett DR, Dailey AT, Vaccaro AR: Vertebral artery injuries associated with cervical spine injuries: a review of the literature. J Spinal Disord Tech 21: 252-258, 2008
- Fountas KN, Kapsalaki EZ, Karampelas I, Feltes CH, Dimopoulos VG, Machinis TG, et al.: Results of long-term follow-up in patients undergoing anterior screw fixation for type II and rostral type III odontoid fractures. Spine (Phila Pa 1976) 30: 661-669, 2005
- Golob JF Jr, Claridge JA, Yowler CJ, Como JJ, Peerless JR: Isolated cervical spine fractures in the elderly: a deadly injury. J Trauma 64: 311-315, 2008
- Grauer JN, Shafi B, Hilibrand AS, Harrop JS, Kwon BK, Beiner JM, et al.: Proposal of a modified, treatment-oriented classification of odontoid fractures. Spine J 5: 123-129, 2005
- Hadley MN, Dickman CA, Browner CM, Sonntag VK: Acute axis fractures: a review of 229 cases. J Neurosurg 71(5 Pt 1): 642-647, 1989
- Huybregts JG, Jacobs WC, Vleggeert-Lankamp CL: The optimal treatment of type II and III odontoid fractures in the elderly: a systematic review. Eur Spine J 22: 1-13, 2013
- Jang D, Kim C, Lee SJ, Kim J: Delayed brain infarction due to bilateral vertebral artery occlusion which occurred 5 days after cervical trauma. J Korean Neurosurg Soc 56: 141-145, 2014
- 21. Kalantar SB: Fractures of the C1 and C2 vertebrae. **Semin Spine Surg 25**: 23-35, 2013
- Kim BS, Yoo DS, Huh PW, Cho KS, Lee SB: Atlantoaxial transpedicular screw fixation for the management of traumatic upper cervical spine instability. J Korean Neurotraumatol Soc 6: 143-149, 2010

- Kim D, Jang Y, Whang K, Kim J, Cho S: Emergent vertebral artery embolization during C12 screw fixation for rheumatoid arthritis. Korean J Neurotrauma 17: 199-203. 2021
- Lee BJ, Kim M, Jeong SK, Lee S, Jeon SR, Roh SW, et al.: Comparison
 of the accuracy of C1 pedicle screw fixation using fluoroscopy and freehand techniques in patients with posterior arch thickness of less than 4
 mm. Oper Neurosurg (Hagerstown) 19: 429-435, 2020
- Lee JS, Son DW, Lee SH, Ki SS, Lee SW, Song GS: Comparative analysis
 of surgical outcomes of C1-2 fusion spine surgery between intraoperative computed tomography image based navigation-guided operation
 and fluoroscopy-guided operation. J Korean Neurosurg Soc 63:
 237-247. 2020
- Lee S, Hur JW, Lee JB, Park JH, Park D, Park SJ, et al.: Radiological evaluation of atlantoaxial fusion using C2 translaminar screws and C2 pedicle screws: does the screw halo sign imply fusion failure? Medicine (Baltimore) 101: e31496, 2022
- Lee SH, Park DH, Kim SD, Huh DS, Kim KT: Analysis of 3-dimensional course of the intra-axial vertebral artery for C2 pedicle screw trajectory: a computed tomographic study. Spine (Phila Pa 1976) 39: E1010-E1014, 2014
- Lee SH, Sung JK: Anterior odontoid fixation using a 4.5-mm Herbert screw: the first report of 20 consecutive cases with odontoid fracture.
 Surg Neurol 66: 361-366; discussion 366, 2006
- Levine AM, Edwards CC: The management of traumatic spondylolisthesis of the axis. J Bone Joint Surg Am 67: 217-226, 1985
- Li G, Wang Q, Liu H, Hong Y: Individual surgical strategy using posterior lag screw-rod technique for unstable atypical Hangman's fracture based on different fracture patterns. World Neurosurg 119: e848-e854, 2018
- 31. Li XF, Dai LY, Lu H, Chen XD: A systematic review of the management of hangman's fractures. **Eur Spine J 15**: 257-269, 2006
- 32. Liu J, Li Y, Wu Y: One-stage posterior C2 and C3 pedicle screw fixation or combined anterior C2-C3 fusion for the treatment of unstable hangman's fracture. **Exp Ther Med 5**: 667-672, 2013
- Longo UG, Denaro L, Campi S, Maffulli N, Denaro V: Upper cervical spine injuries: indications and limits of the conservative management in Halo vest. A systematic review of efficacy and safety. Injury 41: 1127-1135, 2010
- Maserati MB, Stephens B, Zohny Z, Lee JY, Kanter AS, Spiro RM, et al.:
 Occipital condyle fractures: clinical decision rule and surgical management. J Neurosurg Spine 11: 388-395, 2009
- Menendez JA, Wright NM: Techniques of posterior C1-C2 stabilization.
 Neurosurgery 60(1 Suppl 1): S103-S111, 2007
- Murphy H, Schroeder GD, Shi WJ, Kepler CK, Kurd MF, Fleischman AN, et al.: Management of Hangman's fractures: a systematic review. J Orthop Trauma 31 Suppl 4: S90-S95, 2017
- Park JH, Kang DH, Lee MK, Yoo B, Jung SK, Hwang SH, et al.: Advantages of direct insertion of a straight probe without a guide tube during anterior odontoid screw fixation of odontoid fractures. Spine (Phila Pa 1976) 41: E541-547, 2016
- 38. Park JW, Kim KT, Sung JK, Park SH, Seong KW, Cho DC: Biomechani-

- cal comparison of inter-fragmentary compression pressures: lag screw versus Herbert screw for anterior odontoid screw fixation. **J Korean Neurosurg Soc 60**: 498-503, 2017
- 39. Platzer P, Thalhammer G, Ostermann R, Wieland T, Vécsei V, Gaebler C: Anterior screw fixation of odontoid fractures comparing younger and elderly patients. **Spine (Phila Pa 1976) 32**: 1714-1720, 2007
- Pommier B, Ollier E, Pelletier JB, Castel X, Vassal F, Tetard MC: Conservative versus surgical treatment for odontoid fracture: is the surgical treatment harmful? Systematic review and meta-analysis. World Neurosurg 141: 490-499.e2, 2020
- Prost S, Barrey C, Blondel B, Fuentes S, Barresi L, Nicot B, et al.: Hangman's fracture: management strategy and healing rate in a prospective multi-centre observational study of 34 patients. Orthop Traumatol Surg Res 105: 703-707, 2019
- 42. Robinson AL, Olerud C, Robinson Y: Epidemiology of C2 fractures in the 21st century: a national registry cohort study of 6,370 patients from 1997 to 2014. **Adv Orthop 2017**: 6516893, 2017
- 43. Schroeder GD, Kepler CK, Kurd MF, Paul JT, Rubenstein RN, Harrop JS, et al.: A systematic review of the treatment of geriatric type II odontoid fractures. **Neurosurgery 77 Suppl 4**: S6-S14, 2015
- Shim YW, Paeng SH, Lee KS, Kim ST, Lee WH: Trigeminal neuralgia resulting from delayed cervical cord compression after acute traumatic fracture of odontoid process. Korean J Neurotrauma 15: 38-42, 2019

- Son JI, An TY, Ko MJ, Park SW, Lee YS: Occlusion of both vertebral arteries with development of collateral circulation from the deep cervical artery after cervical spine trauma. Korean J Neurotrauma 18: 374-379, 2022
- 46. Southwick WO: Management of fractures of the dens (odontoid process). **J Bone Joint Surg Am 62**: 482-486, 1980
- 47. Subach BR, Morone MA, Haid RW Jr, McLaughlin MR, Rodts GR, Comey CH: Management of acute odontoid fractures with single-screw anterior fixation. **Neurosurgery 45:** 812-819; discussion 819-820, 1999
- Sung MJ, Kim KT, Hwang JH, Sung JK, Cho DC: Safe margin beyond dens tips to ventral dura in anterior odontoid screw fixation: analysis of three-dimensional computed tomography scan of odontoid process. J Korean Neurosurg Soc 61: 503-508, 2018
- 49. Turtle J, Kantor A, Spina NT, France JC, Lawrence BD: Hangman's fracture. **Clin Spine Surg 33**: 345-354, 2020
- Vaccaro AR, Madigan L, Ehrler DM: Contemporary management of adult cervical odontoid fractures. Orthopedics 23: 1109-1113; quiz 1114-1115. 2000
- Wu YS, Lin Y, Zhang XL, Tian NF, Sun LJ, Xu HZ, et al.: Management of Hangman's fracture with percutaneous transpedicular screw fixation.
 Eur Spine J 22: 79-86, 2013
- Yi HJ: Epidemiology and management of iatrogenic vertebral artery injury associated with cervical spine surgery. Korean J Neurotrauma 18:34-44, 2022